FOOT AND HOOF ANATOMY

Parasagittal Section of Foot

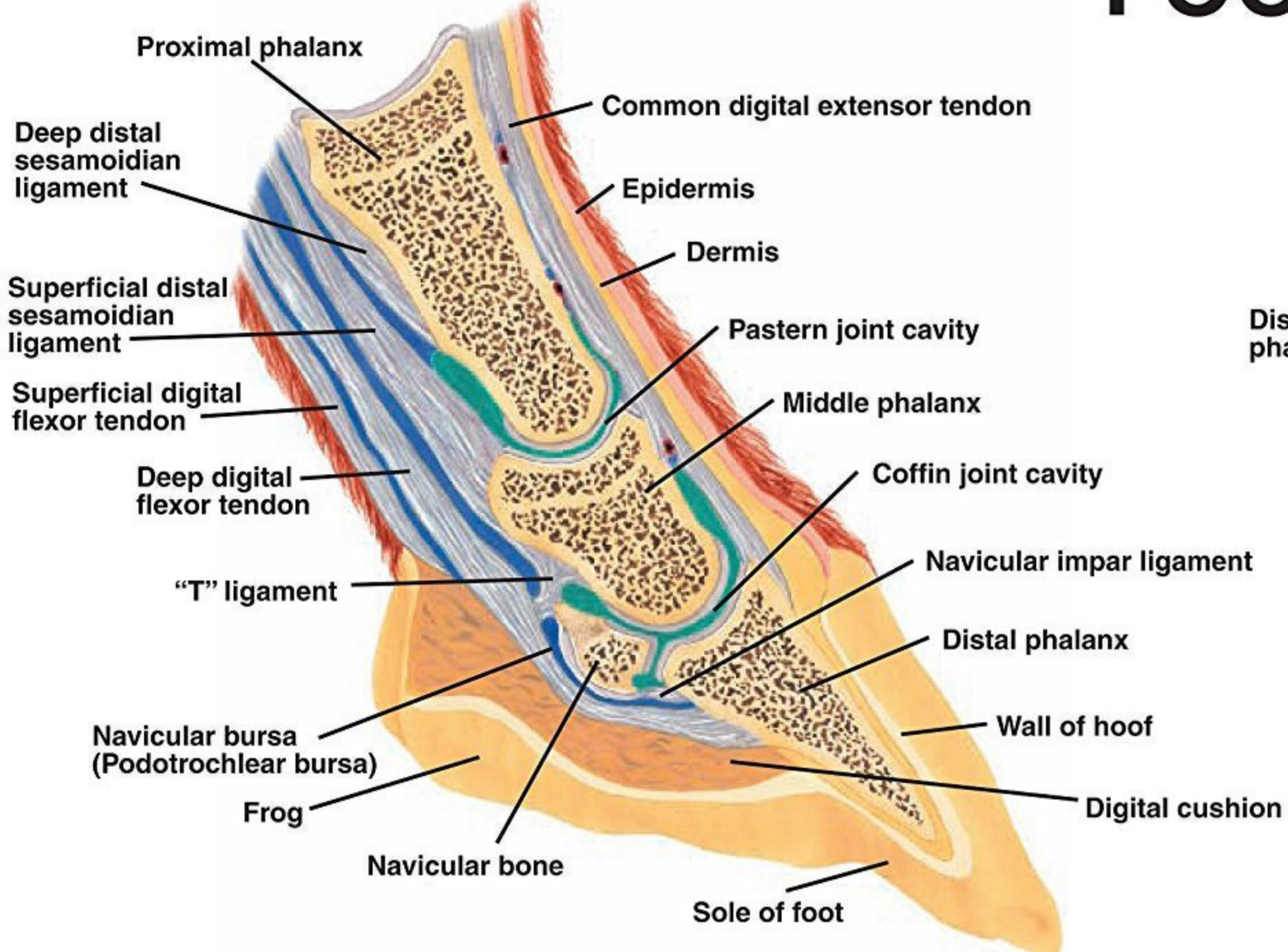

Sole of a Trimmed Foot

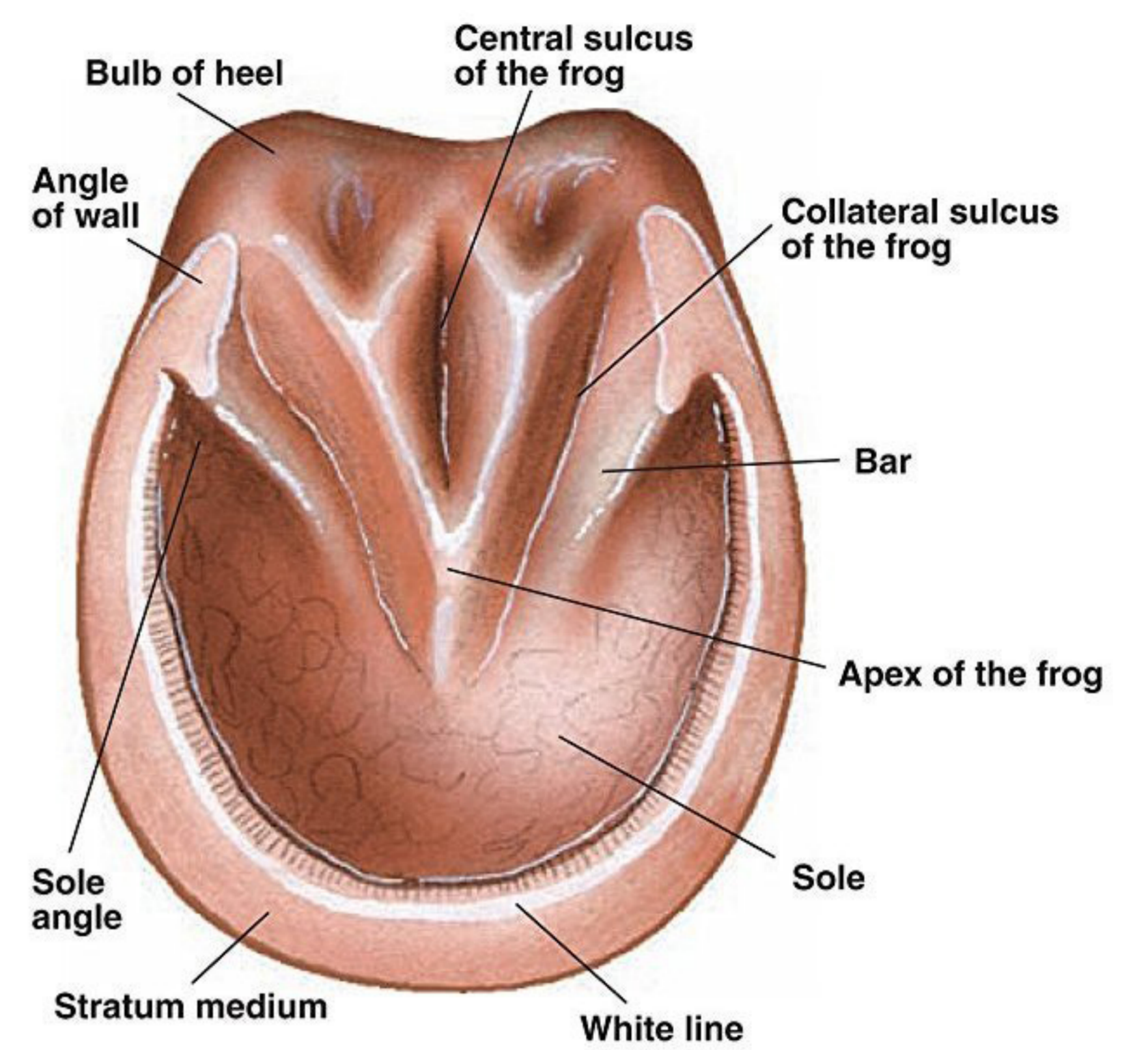

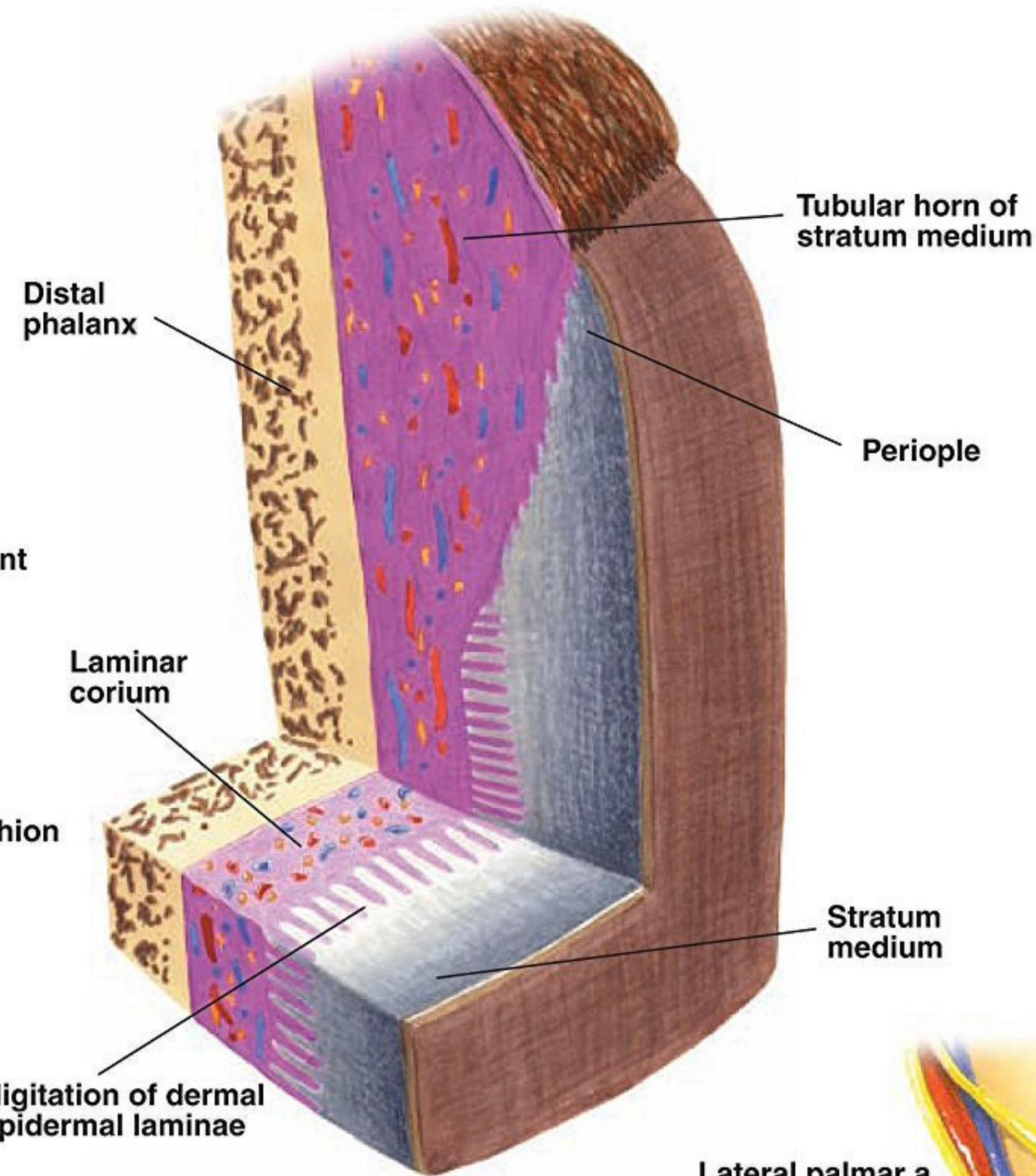

Layers of the Hoof

Neurovascular Anatomy



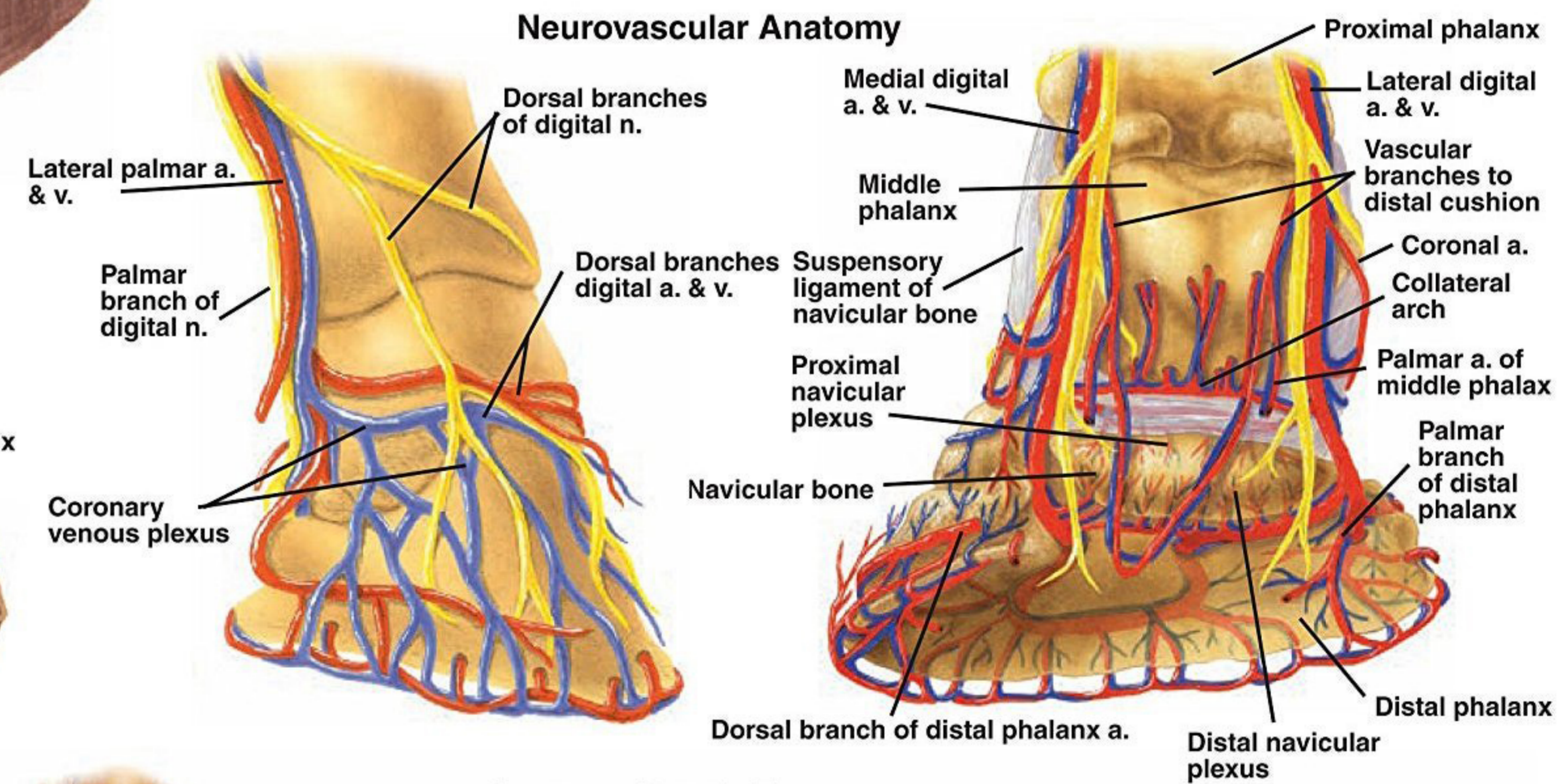

Stages of Laminitis



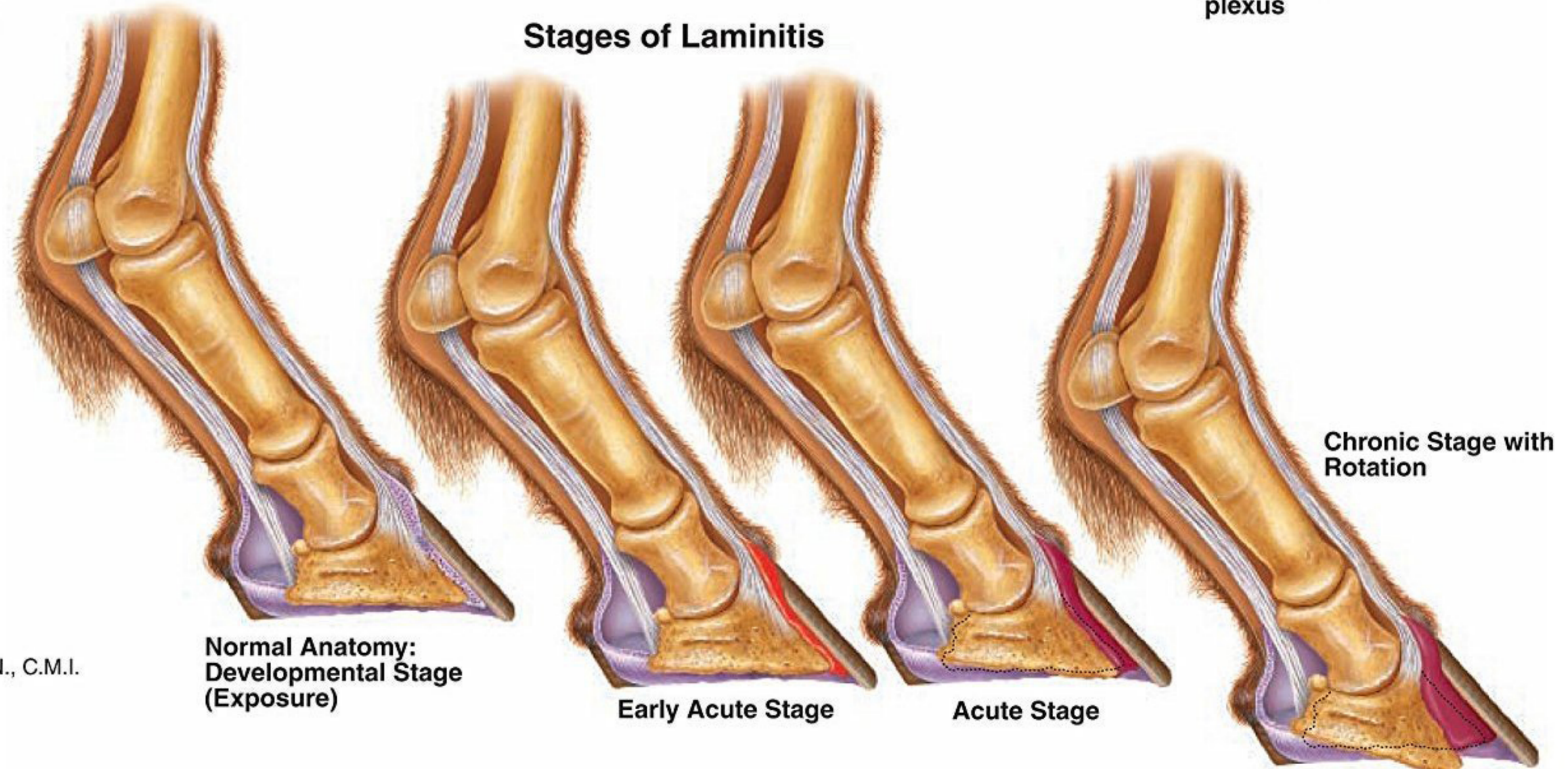

Corium Anatomy



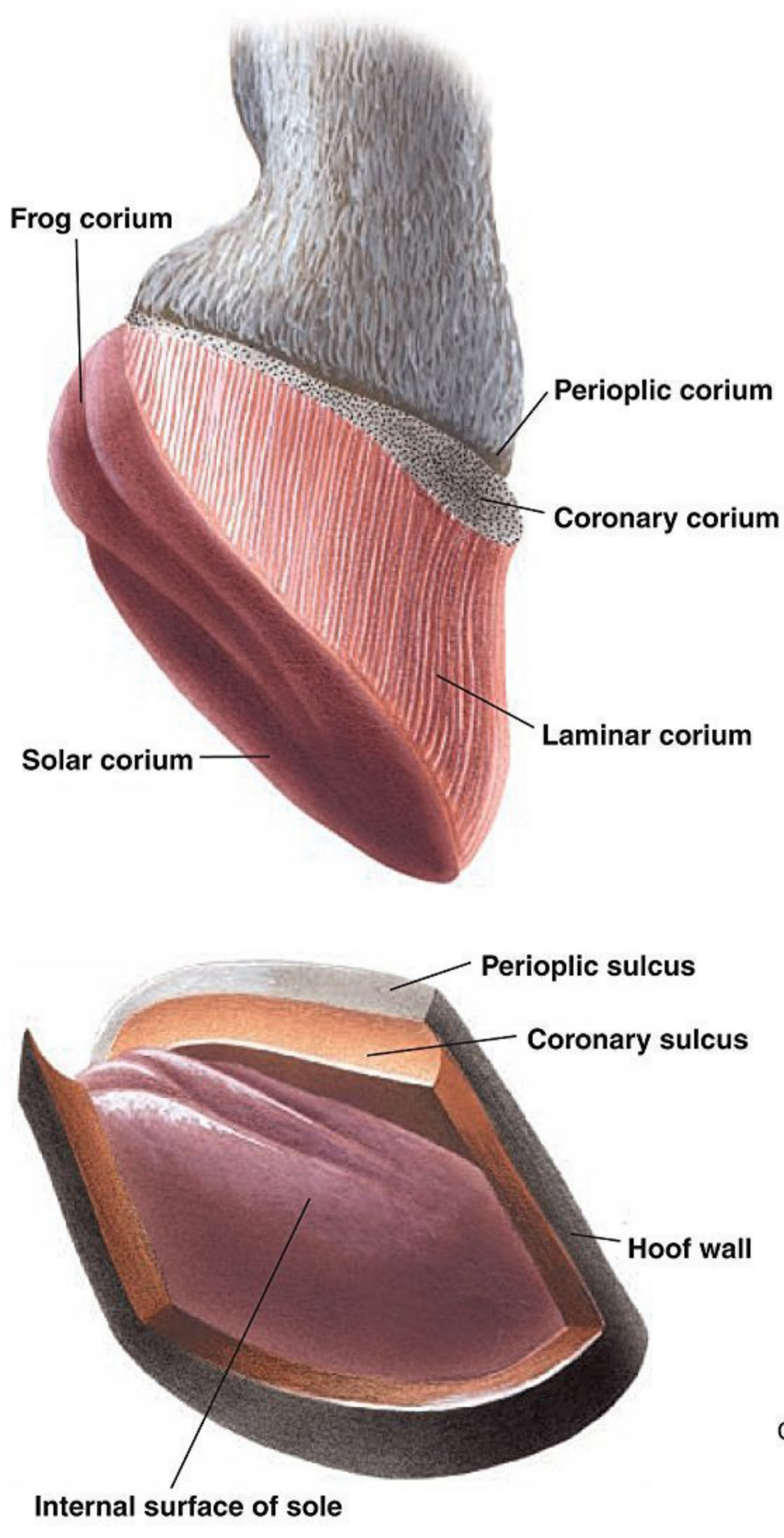

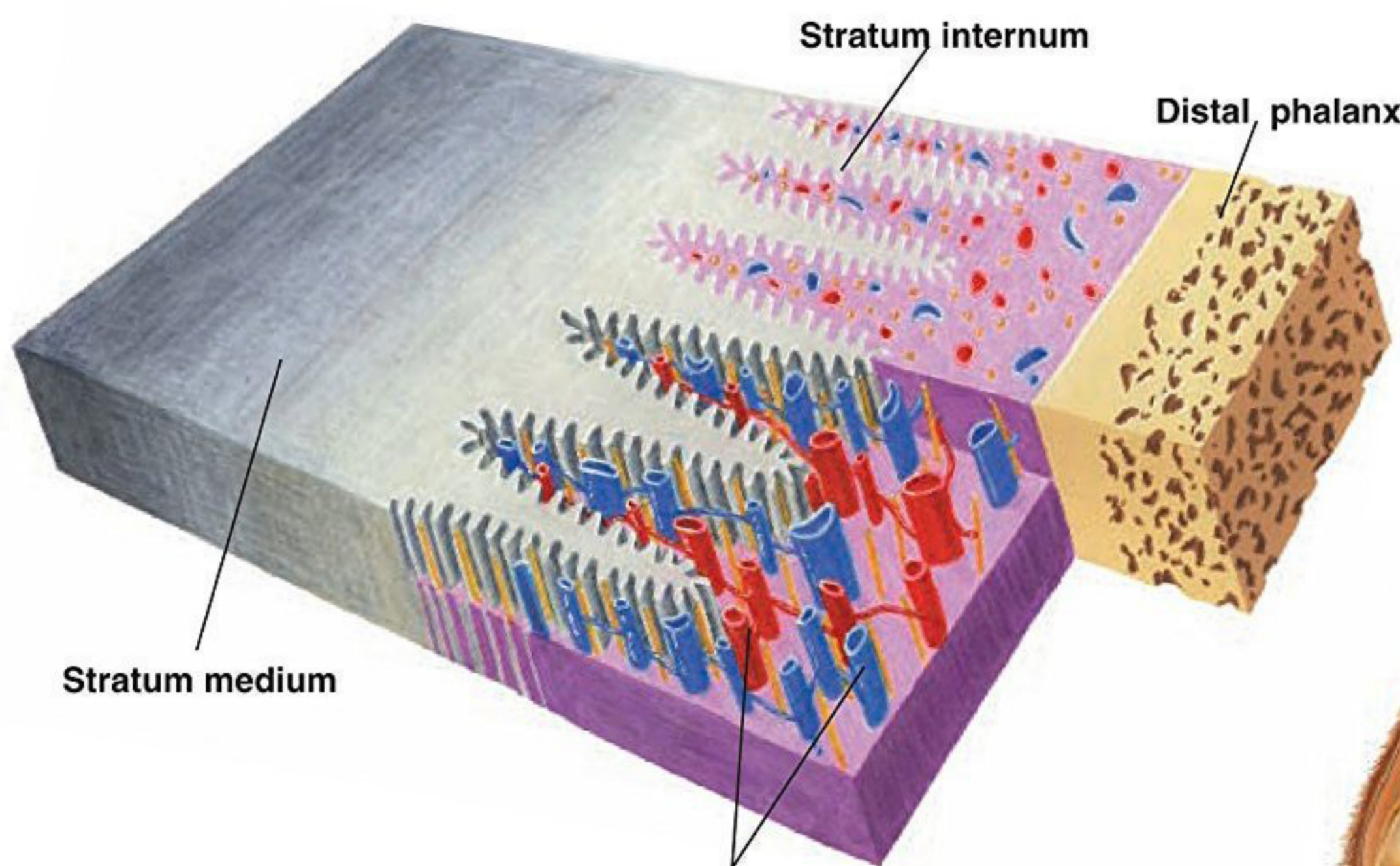

Interdigitation of Dermal and Epidermal Laminae

ZESC1 Foot and Hoof Anatomy

Copyright 1999 Equine Network
656 Quince Orchard Rd, #600
Gaithersburg, MD 20878
Toll-free: 1-800-952-5813
Order online at HorseBooksEtc.com

Artwork by Susan E. Hakola, B.S., R.N., C.M.I.
and Jeffrey B. Dirig, B.S.